

Assessment of side effects of radiation therapy in patients with COVID-19 treated for early-stage breast cancer.

S. Allali¹, V. Servois², A. Beddok¹, A. Fourquet¹, Y. Kirova¹

- 1 Department of radiation oncology, Institute Curie Paris
- 2 Radiology department, Institute Curie Paris

INTRODUCTION

The Covid-19 caused by the SARS-COV-2 coronavirus is at the origin of a global pandemic. This pandemic has prompted the current health system to reorganize and rethink the care offered by health establishments. We report the early and late toxicity in patients infected with COVID-19 treated at the same time for early-stage breast cancer (BC) toxicity

AIM

does covid 19 increase the risk of acute and late side effects during and after breast irradiation?

METHOD

This is a monocentric prospective study. The inclusion criteria were to be irradiated for early stage breast cancer and to have a positive COVID diagnosis on a PCR test and / or a lung computed tomography (CT) scan . All of them needed 6 months follow up clinic CT scan to evaluate the lung status. Radiotherapy (RT) consisted of 50 Gy to the breast or chest wall with

RESULTS

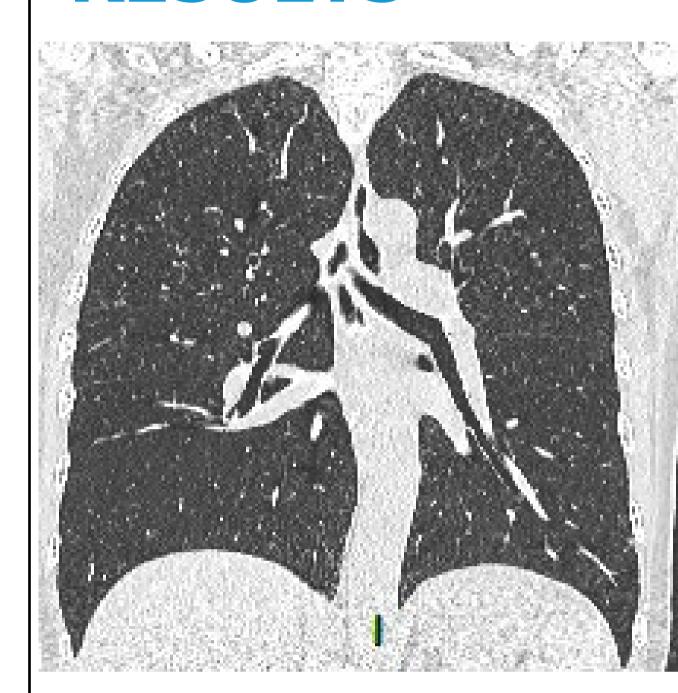

CT before COVID disease:
Normal

(frontal reconstruction)

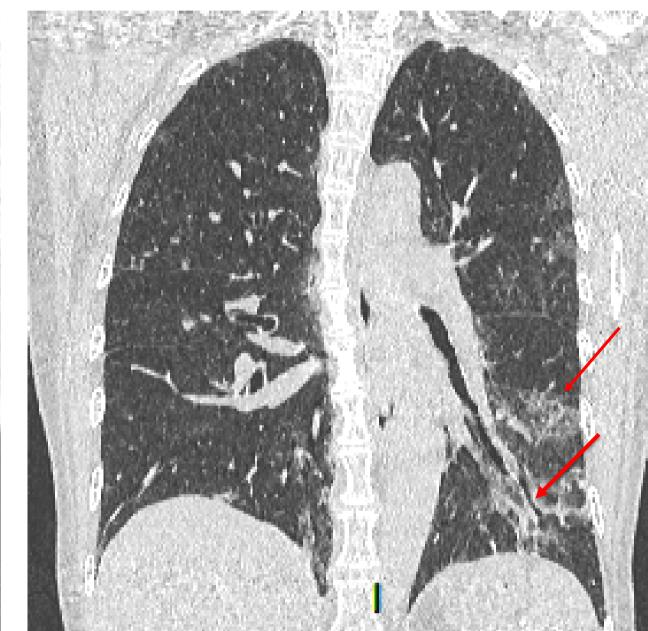

CT Baseline of COVID Disease:

Presence of areas

associating ground glass opacities, reticulations and peribronchial thickenings in the left lower lobe (arrows) (Frontal reconstruction)

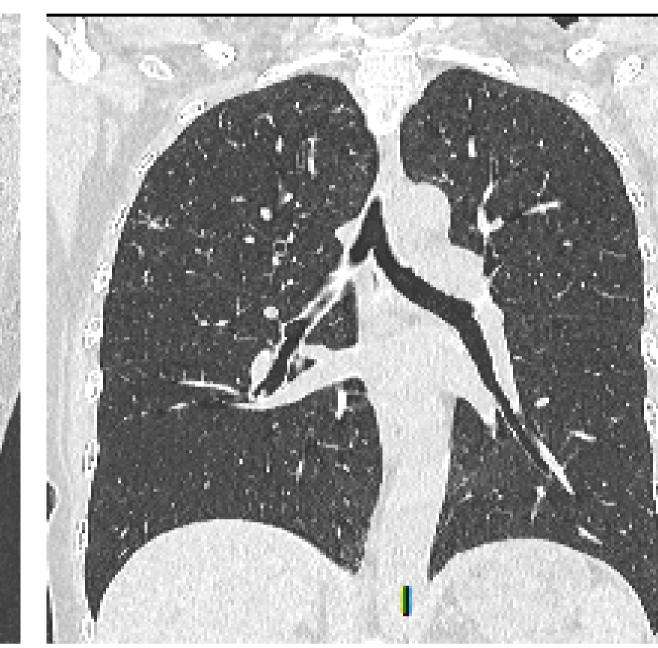

CT after 6 months of COVID disease:
Absence of sequellar lesions.

(Frontal reconstruction)

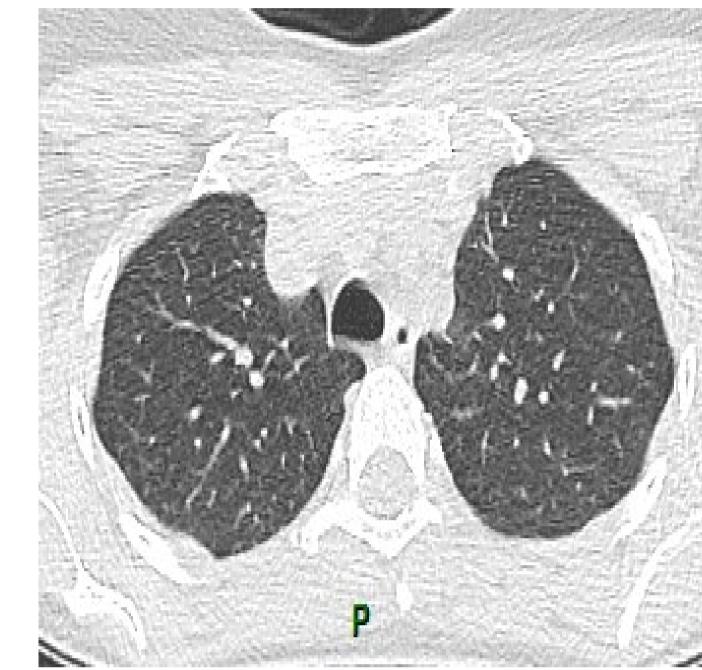

CT before COVID disease:
Normal

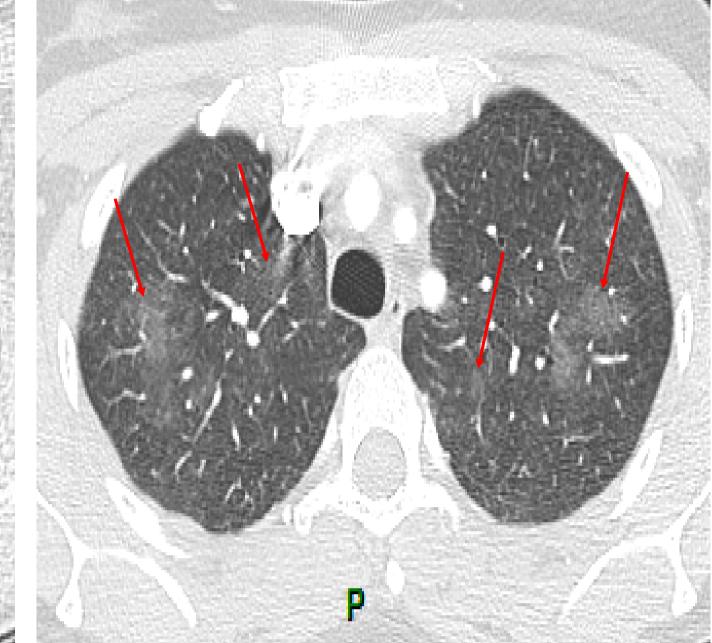

CT Baseline of COVID
Disease:

Presence of central and peripheral ground glass opacities areas predominant in the two upper lobes (arrows)

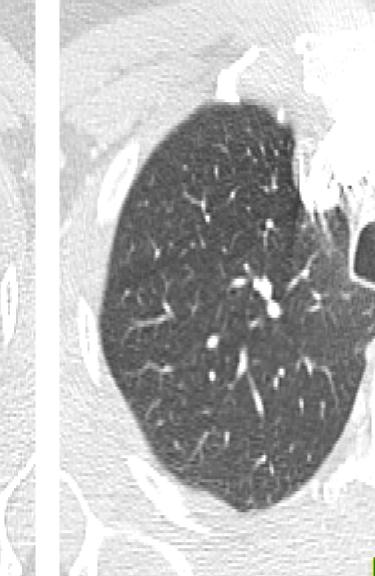

instit

CT after 6 m COVID disectors
Absence of lesions

CONCLUSIONS

The half-year follow-up of prospective COVID19+ cohort, treated for early stage BC demonstrated an acceptable toxicity profile with few low-grade adverse events. It seems that the COVID 19 infection does not appear to increase the side effects of RT. Therefore the RT should not be delayed.

REFERENCES

15.

Allali S, Beddok A, Kirova Y. Is cancer a prognostic factor for severe COVID-19, especially for breast cancer patients?
Cancer/Radiothérapie 2021.
https://doi.org/10.1016/j.canrad.2021.06.0

ACKNOWI FDGFMFNTS

Institute Curie Paris. Radiotheral department of Institute Curie Pa

Special thanks to MD. Youlia Kir

CONTACT INFORMATION

Email · Sofiano allali pro@gmail